

FIG 1

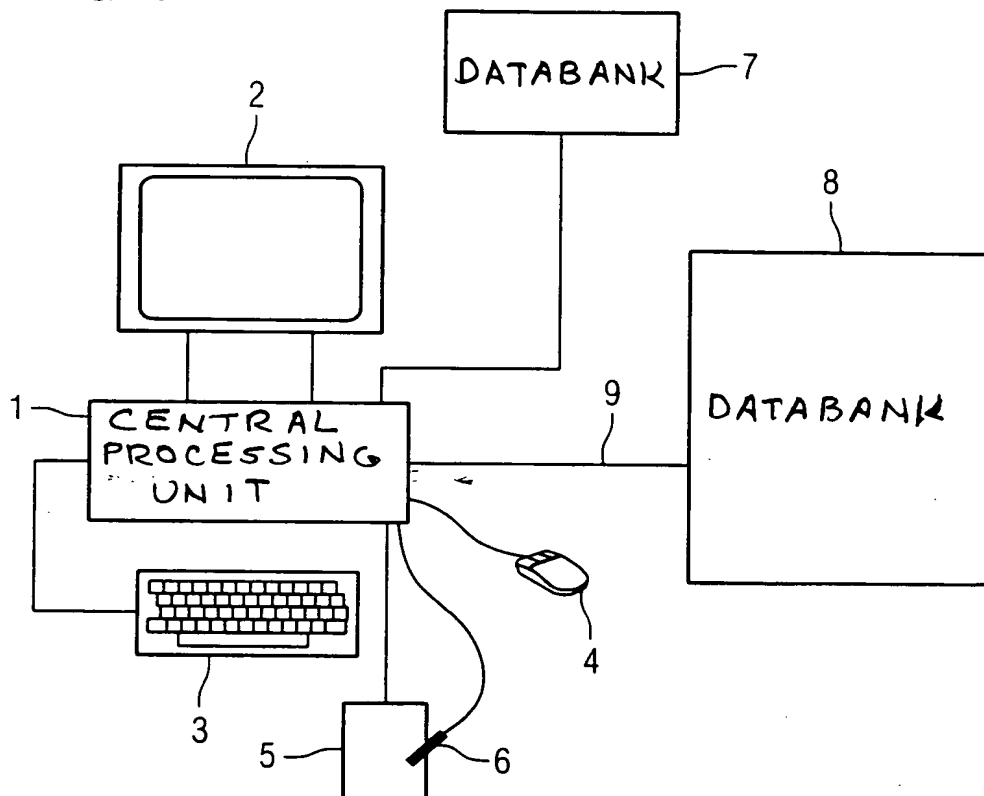

FIG 2



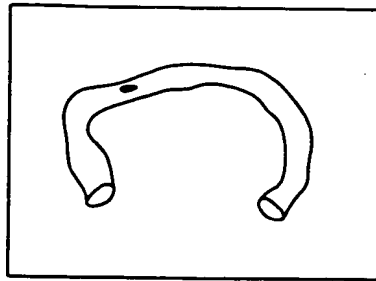

MR lower intestine colon
various expert opinion levels:

- experts
- specialist doctor
- assistant doctor
- beginner

Considered by the doctor



FIG 3



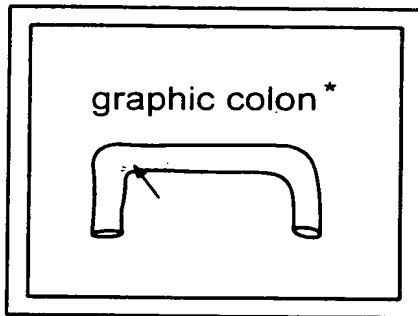

*stored with all anatomical and pathophysiological information

FIG 4

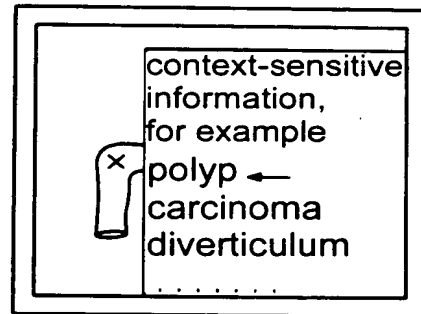

FIG 5

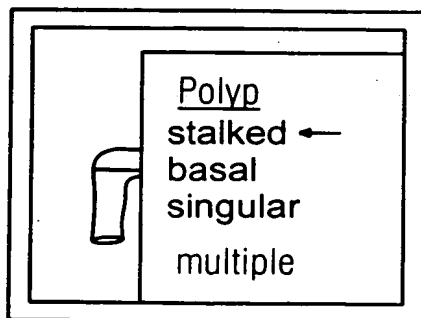

FIG 6



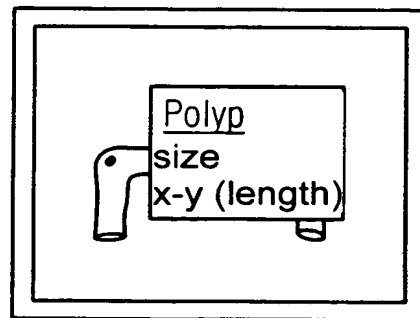

and end of the finding

FIG 7



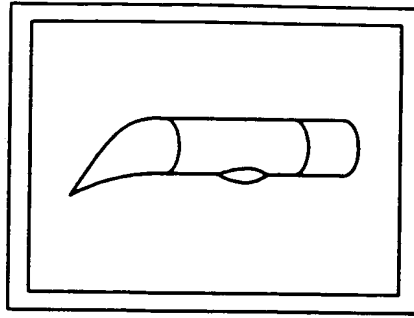

for example, liver diagnostic
Gastro

FIG 8



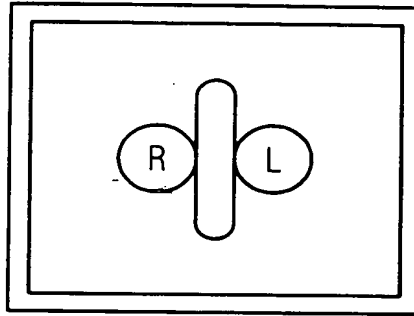

for example, thyroid diagnostic
NUK

FIG 9



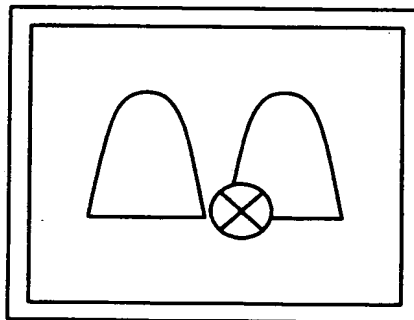

for example, lung diagnostic
Cardiac

FIG 10

